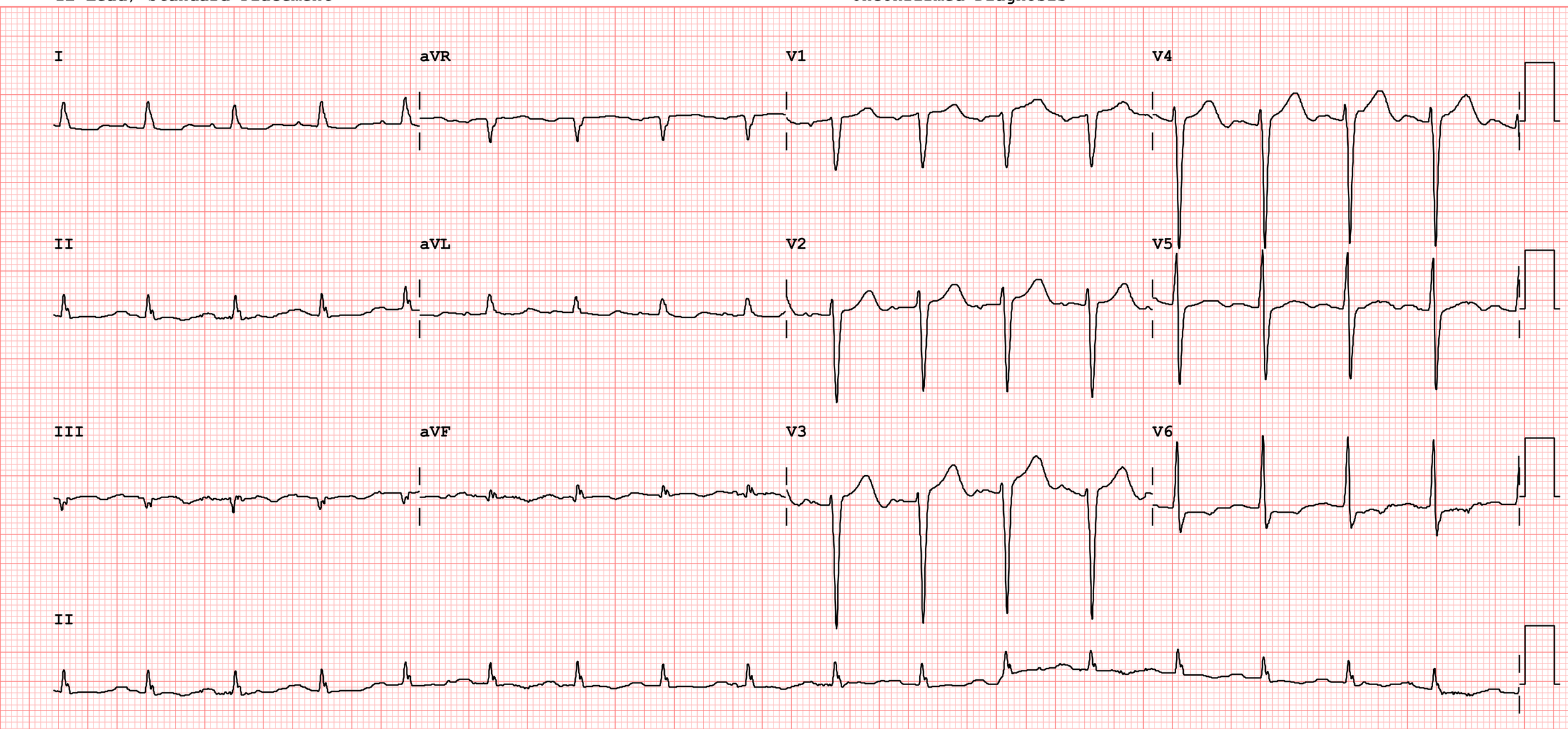
MA HALEEM 04/12/2020 17:17:24

75 Years Male SRINIVASA HEART CENTRE,HNK,WGL.

Rate	102	. SINUS TACHYCARDIA	rate> 99
RR	588	. PROBABLE LEFT ATRIAL ENLARGEMENT	P >50mS, <-0.10mV V1
PR	206	. ABNORMAL R-WAVE PROGRESSION, LATE TRANSITION	QRS area<0 in V5/V6
QRSD	94	. INFERIOR INFARCT, AGE INDETERMINATE	Q>35mS, T neg, II III aVF
QT	367	. ST ELEVATION, CONSIDER ANTEROLATERAL INJURY	ST >0.15mV, I aVL V2-V6
QTcB	479	. BASELINE WANDER IN LEAD(S) V6	
QTcF	438		
--AXIS--			
P	80		
QRS	12		
T	264		

- ABNORMAL ECG -

12 Lead; Standard Placement Unconfirmed Diagnosis



Device: Speed: 25 mm/sec Limb: 10 mm/mV Chest: 10.0 mm/mV F 60~ 0.15-150 Hz 100B CL P?